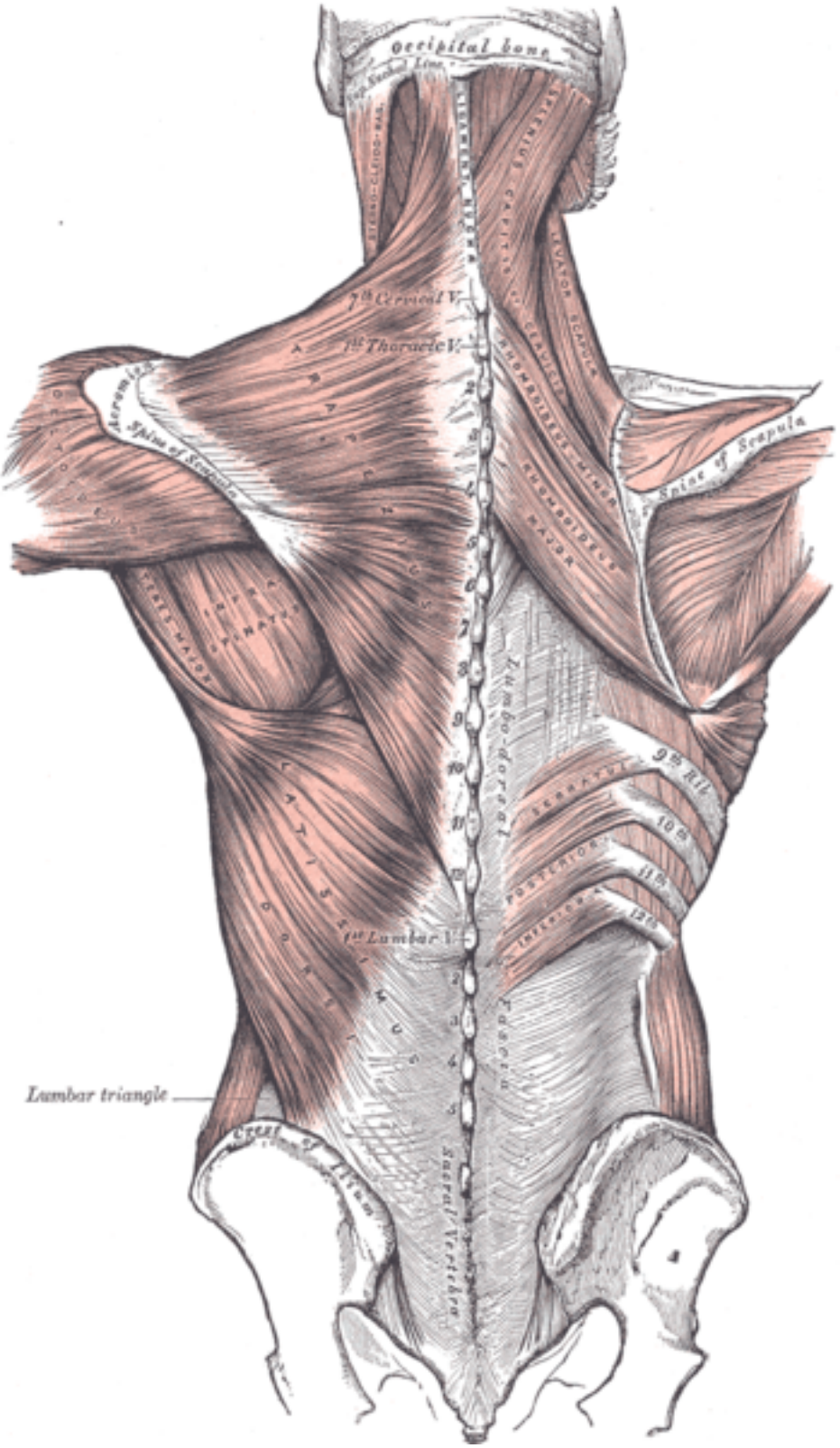
Occipital bone
7th Cervical V.
1st Thoracic V.
Spine of Scapula
Lumbo-dorsal
1st Lumbar V.
Lumbar triangle
Sacral Vertebræ